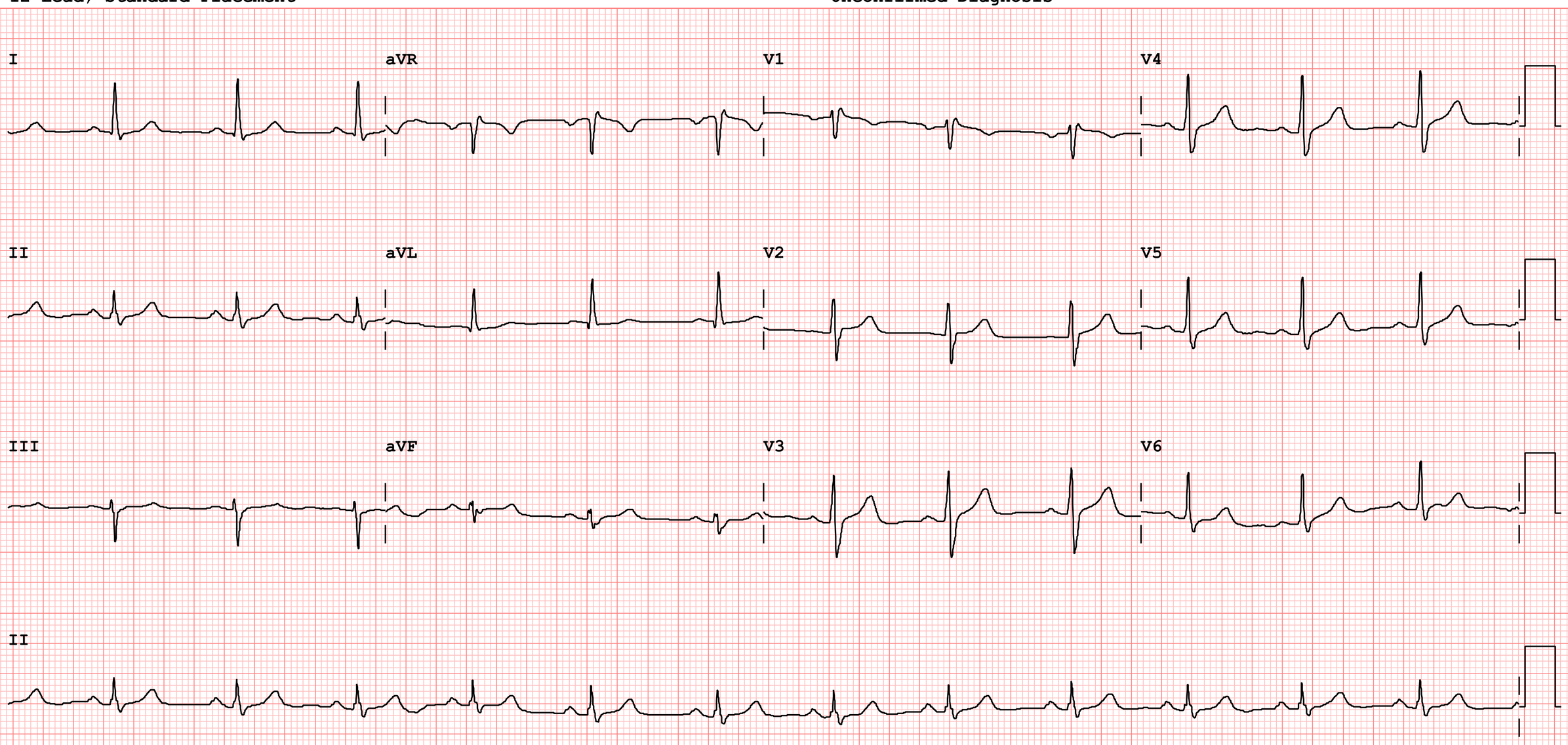
MASHETTY RAMESH 16/11/2020 15:08:17

57 Years Male SRINIVASA HEART CENTRE,HNK,WGL.

Rate	76	. SINUS RHYTHM.....normal P axis, V-rate 50- 99
RR	789	. BORDERLINE INTRAVENTRICULAR CONDUCTION DELAY.....QRSd >112mS
PR	154	. RSR' IN V1 OR V2, RIGHT VCD OR RVH.....QRS area positive & R' V1/V2
QRSD	113	. BASELINE WANDER IN LEAD(S) V1,V2,V4,V5,V6
QT	393	
QTcB	442	
QTcF	425	
--AXIS--		
P	45	
QRS	-6	
T	46	

- OTHERWISE NORMAL ECG -

12 Lead; Standard Placement Unconfirmed Diagnosis



Device: Speed: 25 mm/sec Limb: 10 mm/mV Chest: 10.0 mm/mV F 60~ 0.15-150 Hz 100B CL P?